Signet Ring Adenocarcinoma of the Esophagus, Metastatic to the Skin

Pearls



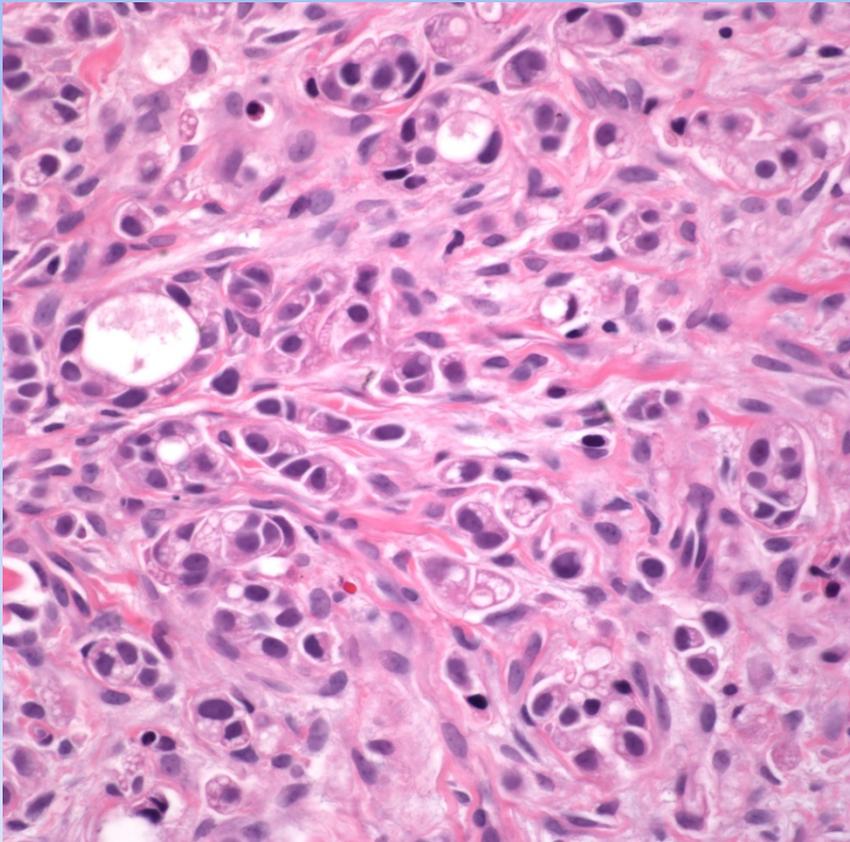

- Cytologically malignant signet ring cells
- Confirm with IHC and mucicarmine
- Rule out metastases
- Rare Primary Signet Ring Adenocarcinomas of the skin, probably eccrine